

arthrosurface[®]

Restoring the Freedom of Motion...

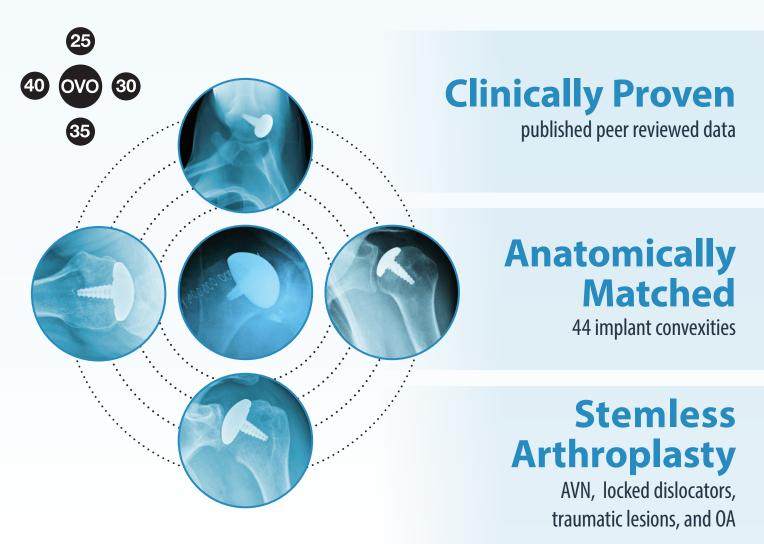



As the outcome scores in this study show, restoring the congruity of the humeral head without altering the soft tissue tension, joint volume, joint height, version or inclination angle allows **improved mobility and function**.

Uribe JW, Botto-van Bemden A, UHZ Sports Medicine Institute, Coral Gables, FL Journal of Shoulder and Elbow Surgery 2009: 1-6





Multiple Diameters & Convexities

to treat a variety of shoulder pathology

Hemiarthroplasty

Osteoarthritis

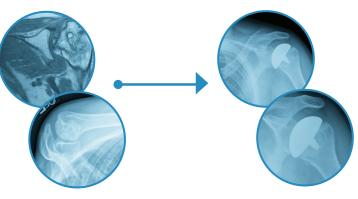

Features:

Ovoid HemiCAP[®] geometry avoids humeral head mismatch

Osteonecrosis/AVN

Patient:

36 y/o male with Neurosarcoidosis with AVN secondary to steroid use

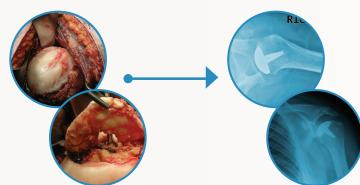

Follow-up: After 6 1/2 years, patient is pain free with full range of motion

Focal & Traumatic Lesions

Patient:

36 y/o male with Focal Traumatic Osteochondral Defect

Patient:

45 y/o male surgeon with a Traumatic Lesion from bicycle accident

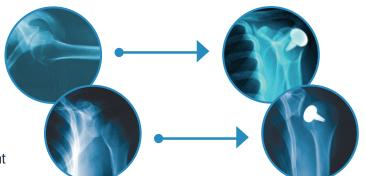

Follow-up:

After 7 years, patient is pain free with full active ROM and normal strength

Follow-up:

After 7 years, patient is at full strength and has no restrictions